Ring Mitosis: What Does That Mean in a Colonic Biopsy?

Mohammed Al-Masqari¹ and Samah Al-Abri²*

¹Department of Histopathology, Royal Hospital, Muscat, Oman

²Histopathology Residency Training Program, Oman Medical Specialty Board, Muscat, Oman

ARTICLE INFO

Article history: Received: 10 August 2020 Accepted: 21 November 2020 Online:

DOI 10.5001/omj.2022.09

77-year-old female with metabolic syndrome, chronic kidney disease, cardiomyopathy with an ejection fraction of 30%, bronchiectasis, interstitial lung disease, and gout is on several medications and regular follow-up. She presented to the accident and emergency department with diarrhea and per rectal bleeding of one-week duration. A digital rectal examination was unremarkable. A computed tomography (CT) scan revealed extensive diffuse diverticular disease of the colon, the sigmoid colon showed soft tissue thickening associated with lumen narrowing, and suspicious lymph nodes were seen. However, the CT scan did not show a mass lesion. This was followed by a colonoscopy which showed unremarkable findings. Multiple colonic biopsies were taken for histopathological examination. A high-power view of the biopsy is shown in Figure 1.

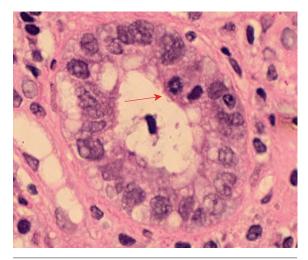

Figure 1: Colonic crypt with the typical ring mitoses (arrow). (Hematoxylin and eosin stain, magnification = $40 \times$).

Question

- 1. What is the most likely diagnosis?
 - a. Inflammatory bowel disease.
 - b. Non-steroidal anti-inflammatory drugs induced colitis.
 - c. Colchicine-induced colitis.
 - d. Infectious colitis.
 - e. Allergic colitis.

Answer

c. Colchicine-induced colitis.

DISCUSSION

A wide range of histopathological changes can be seen in drug-related injury in the gastrointestinal tract. The histopathological findings are usually non-specific. Rendering a specific diagnosis of drug-induced injury is sometimes challenging as the morphological and the clinical features overlap. Correlation with clinical findings and checking the drug chart is important for accurate diagnosis. Colchicine is a drug that is used in the treatment of gout and many rheumatological disorders. Its toxicity is frequently seen in patients with renal failure and liver disease.1 Patients with colchicine colitis usually present with abdominal pain and diarrhea. The mucosal injury can affect both upper and lower gastrointestinal tract.² This drug prevents the polarization of tubulin into microtubules resulting in mitotic arrest.3 Hence, frequent epithelial mitosis including ring-type mitosis is seen [Figure 1]. Reactive atypia featuring nuclear crowding and hyperchromasia can also be seen.

The top differential diagnoses of colchicine toxicity are toxicity-related changes caused by Taxane and mycophenolate mofetil injury. In Taxane

toxicity (which is a chemotherapy agent used for solid organ malignant neoplasm), the histopathologic changes are indistinguishable from changes caused by colchicine toxicity (i.e., there will be mitotic arrest and apoptotic bodies). The main difference is the chromatin in Taxane will be more clumped rather than in a ring pattern. The second differential diagnosis is an injury caused by mycophenolate mofetil. The crypts in mycophenolate mofetil toxicity will show numerous apoptosis with crypts dropout while the typical arrested mitosis seen in colchicine toxicity is not a feature. In both cases, correlation with medication history is essential for final diagnosis.⁴ Once the drug is stopped, the symptoms related to colchicine toxicity and the associated histologic findings disappear.

Disclosure

The authors declared no conflicts of interest. The ethics committee at Royal Hospital approved publishing this case presentation.

REFERENCES

- Greenson J, Lauwers G, Montgomery E, Owens S, Polydorides A. Diagnostic pathology. 2nd ed. Philadelphia: ELSEVIER.
- Shih A, Misdraji J. Drug-induced pathology of the upper gastrointestinal tract. Diagn Histopathol 2017;23(2):84-95.
- 3. Marginean EC. The ever-changing landscape of druginduced injury of the lower gastrointestinal tract. Arch Pathol Lab Med 2016 Aug;140(8):748-758.
- 4. Gordon IO, Konda V, Noffsinger AE. Drug-induced injury of the gastrointestinal tract. Surg Pathol Clin 2010 Jun;3(2):361-393.

